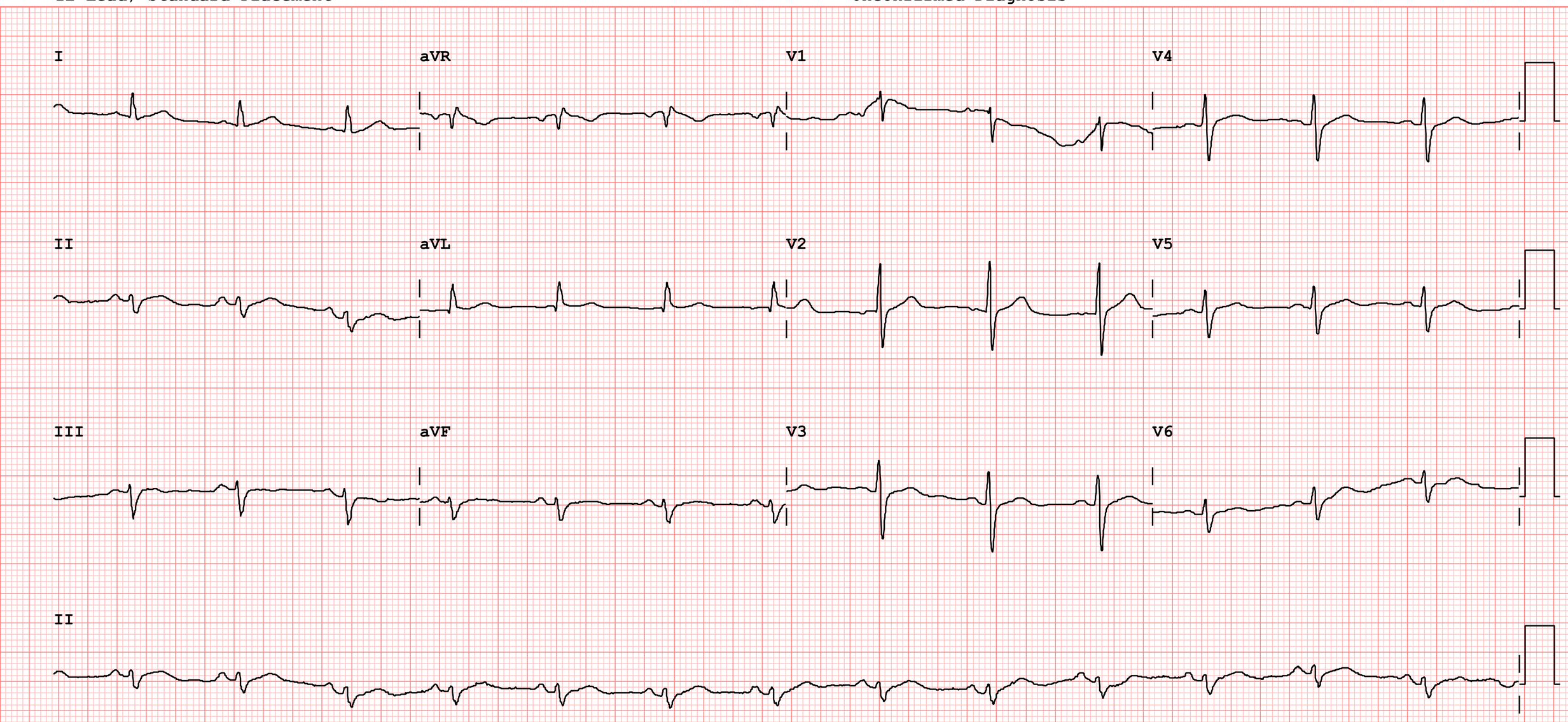
ARIF 19/03/2022 17:27:15

53 Years Male SRINIVASA HEART CENTRE,HNK,WGL.

Rate	82	. SINUS RHYTHM	normal P axis, V-rate 50- 99
RR	732	. LEFT ANTERIOR FASCICULAR BLOCK	axis(240,-40), init forces inf
PR	141	. BORDERLINE LOW VOLTAGE, EXTREMITY LEADS	all extremity leads <0.6mV
QRSD	91	. ABNORMAL R-WAVE PROGRESSION, EARLY TRANSITION	QRS area>0 in V2
QT	354		
QTcB	414		
QTcF	393		
--AXIS--			
P	72		
QRS	-45		
T	26		

- ABNORMAL ECG -

12 Lead; Standard Placement Unconfirmed Diagnosis



Device: Speed: 25 mm/sec Limb: 10 mm/mV Chest: 10.0 mm/mV F 60~ 0.15-150 Hz 100B CL P?